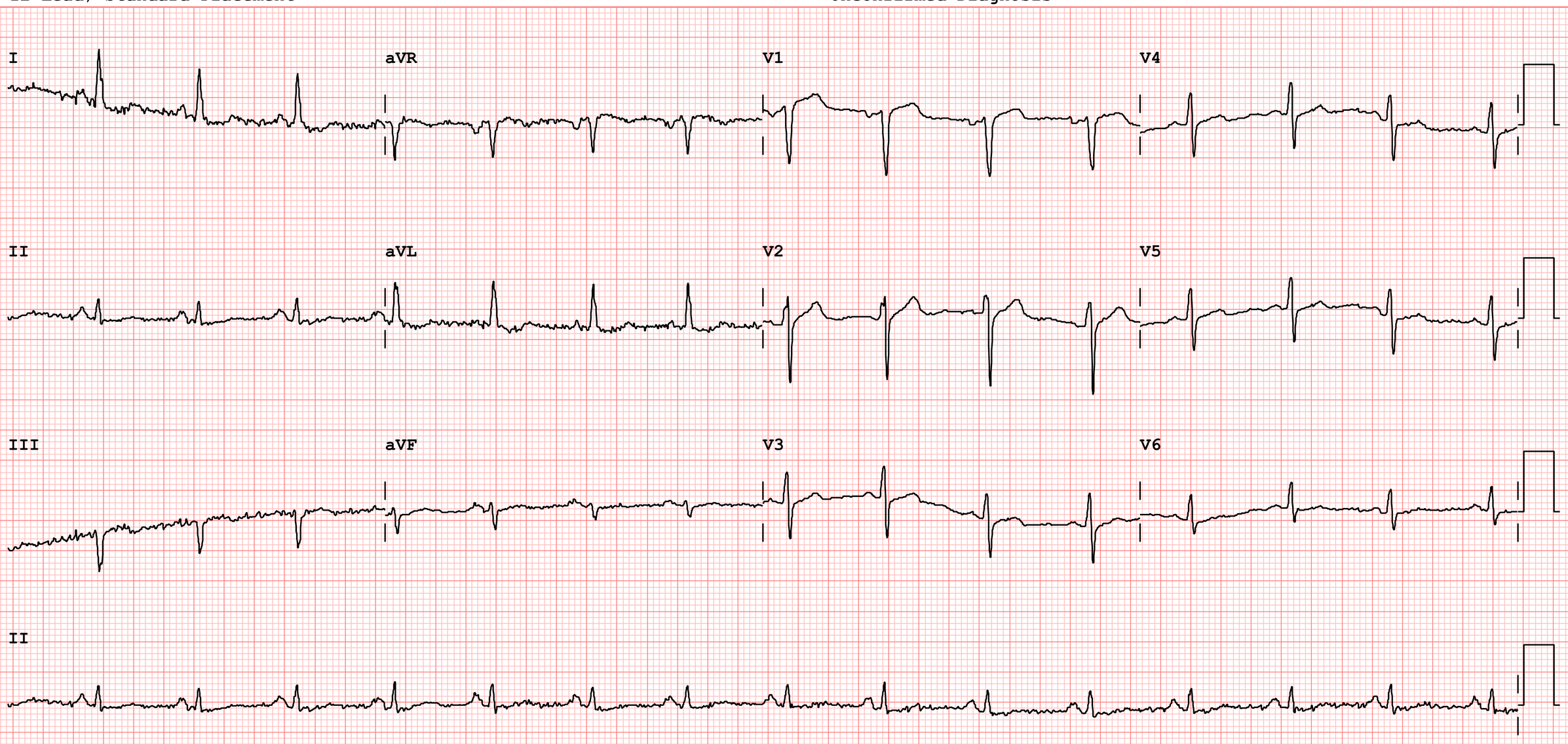
SRIRANGAM RANCHARYULU 09/03/2021 10:34:16

45 Years Male SRINIVASA HEART CENTRE,HNK,WGL.

Rate	91	. SINUS RHYTHM	normal P axis, V-rate 50- 99
RR	659	. PROBABLE LEFT ATRIAL ENLARGEMENT	P >50mS, <-0.10mV V1
PR	132	. MINIMAL ST DEPRESSION, LATERAL LEADS	ST <-0.04mV, I aVL V5 V6
QRSD	80		
QT	281		
QTcB	346		
QTcF	323		
--AXIS--			
P	42		
QRS	-12		
T	55		

- BORDERLINE ECG -

12 Lead; Standard Placement Unconfirmed Diagnosis



Device: Speed: 25 mm/sec Limb: 10 mm/mV Chest: 10.0 mm/mV F 60~ 0.15-150 Hz 100B CL P?